

# TANTIA UNIVERSITY JOURNALOF HOMOEOPATHY AND MEDICAL SCIENCE

www.tjhms.com

#### CASE REPORT

# A CASE REPORT ON SUBCONJUNCTIVAL HAEMORRHAGE

# Ajay Vishwakarma

Chandola Homoeopathic Medical College and Hospital, Rudrapur, U S Nagar, Uttarakhand

#### **Abstract**

Received- 15/03/2022 Revised- 25/03/2022 Accepted- 30/03/2022

Key Word-Subconjunctival haemorrhage (SCH), Injury, Inflammation, Arnica Montana

Corresponding Author:-Ajay Vishwakarma, Chandola Homoeopathic Medical College and Hospital, Rudrapur, U S Nagar, Uttarakhand Subconjunctival haemorrhage is the term given to breakage of blood vessels on the surface of the eye resulting in extravasation of blood on the surface of the eye. Case Summary: A 37 yrs male presented with haemorrhage from left eye from 1 day. He had a history of eye injury from foreign body. He was also suffering from the inflammation, eye discolouration and pain in his left eye; Systematic case taking followed by repertorisation of the totality of symptoms was done by Synthesis Repertory using RADAR software in order to choose the individualised remedy were Arnica Montana, Aconitum Napellus, Calcarea, Sulphur and Hepar sulphuris were shortlisted.

## **INTRODUCTION**

Subconjunctival haemorrhage (SCH) is a common benign condition of the eye that has characteristic features, such as the painless acute appearance of a sharply circumscribed redness of bleeding underneath the conjunctiva in the absence

of discharge, and inflammation in Reduction contagious areas. in visual acuity is not expected. It can vary from dot-blot haemorrhages to extensive areas of bleeding that render the underlying sclera invisible. Histologically, SCH can be defined as haemorrhage between the

conjunctiva and episclera, and the blood elements are found in the substantia propria of the conjunctiva when a subconjunctival vessel breaks. The incidence of SCH was reported as 2.9% in a study with 8726 patients, and increase with age was observed, particularly over 50 years of age. It is thought that this significant increase depends on the increase of prevalence of systemic hypertension after the age of 50 years; diabetes mellitus, hyperlipidaemia, the use of anticoagulation therapy and becomes more frequent with aging. Generally, SCH is most often seen in the inferior and temporal areas of the conjunctiva, but trauma causes localized haemorrhage at the site of injury, especially in the temporal areas. The fibrous connections under the conjunctiva, including elastic and connective tissues, become more fragile with age, and this can be the reason for easy spread of haemorrhage in older patients. Traumatic SCH is more likely to remain localized around the site of impact compared to diffuse SCH-associated systemic vascular disorders. SCHs are observed more often in summer, and this is related to the high frequency of local traumas in this season.<sup>1</sup>

# Subconjunctival Haemorrhage Causes

Coughing, sneezing, straining, or other similar actions most commonly cause subconjunctival haemorrhages. This

is because they briefly raise blood pressure in your veins. That quick pressure rise can cause capillaries to break.

Trauma to the eye can also cause subconjunctival haemorrhage. Even rubbing your eyes too hard might cause capillaries to break.

Less common causes of subconjunctival haemorrhage include:

- Diabetes
- High Blood Pressure
- Medicines that can make you bleed easily (such as aspirin or blood thinners like Coumadin)

Rarely, subconjunctival haemorrhage is caused by a blood clotting disorder or other blood problem that affects your whole body.<sup>2</sup>

#### **CASE HISTORY**

Personal Data

• Name: Mr. X

• Age: 37 years

• Sex: Male

 Address: T. Camp, Rudrapur, Uttarakhand

• Dated: 12/03/2022

#### **Presenting Complaints**

The patient complains of redness of left eye since 2 days after history of injury from a foreign body. He also complained of pain in eye along with inflammation. He also suffers from fullness of abdomen after eating very often since 2 years.

## **Physical Generals**

• Appetite: Good

• Thirst: Thirsty

• Desire: Sour

• Aversion: Fatty food

• Intolerance: Nothing specific

• Bowel: Satisfactory, Regular

• Bladder: Clear, profuse

• Sleep: Refreshing

• Perspiration: Profuse, Generalized

• RHC: Hot patient

# **Mental Generals**

- Anger <sup>3+</sup>
- Consolation aggravation<sup>3+</sup>
- Want to be alone (company aversion)<sup>3+</sup>
- Memory sharp<sup>2+</sup>
- Dreams of animals<sup>2+</sup>

## **Provisional Diagnosis**

Subconjunctival Haemorrhage<sup>3</sup>

# **Totality of Symptoms**

- Aversion to company
- Consolation aggravation
- Desire for sour things
- Injury of eye from foreign body
- Bleeding from eye
- Red discolouration of eye
- Inflammation of eye
- Pain in eye
- Fullness of abdomen after eating

# Rubrics Selected<sup>4</sup>

Eye – injuries, from- foreign body, from

- 2. Generals- food and drinks sour food, desire
- 3. Mind company aversion to
- 4. Mind consolation agg.
- 5. Eye bleeding from eyes
- 6. Eye complaints of eye left eye
- 7. Eye discolouration red injuries, after
- 8. Eye inflammation injuries, after
- 9. Eye pain sore
- Abdomen fullness, sensation ofeating, after

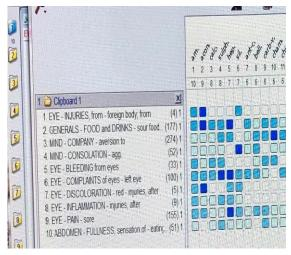

Fig. 1: Repertorial Analysis<sup>4</sup>

## **Prescription**

Arnica Montana 30/6 dose

#### Analysis of the case

After analysis and evaluation of the case the characteristics symptoms were used to form the totality "injury from foreign body, bleeding from eye" were important particulars in this case, "desire for sour things, abdominal fulness after eating" were important physical generals

in this case and "aversion to company, consolation aggravation" were important mentals general in this case.

The selection of remedy was based on repertorisation from RADAR 10 software using Synthesis Repertory 9.1 by Frederick Schroyens<sup>4</sup> with repertorial result showing top five remedies as *Arnica* (18/10), *Aconite* (19/9), *Calcarea* (18/9), *Sulphur* (15/9) and Hepar sulphur (18/8).

### **Basis for Prescription**

Medicine selected on the basis of individualisation, totality of symptoms and consultation with materia medica was *Arnica montana*. Furthermore, Arnica montana was selected as it covers the totality of symptoms covering all the rubrics with the highest score. The case was of blunt injury and Arnica is one of the best medicines for blunt injuries and extravasation of blood. Arnica montana 30/4 doses for 4 days one daily with regular follow ups.

Follow – up

Date	Symptoms	Medicine
12/03/2022	Patients' 1st visit	Arnica montana 30/4 doses
15/03/2022	Redness subsided	Placebo
20/03/2022	Fullness of abdomen reduced	Placebo
25/03/2022	All complaints are relieved, no associated complaints	Placebo

Patient before treatment

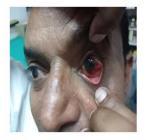

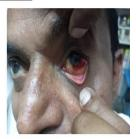

Patient after treatment

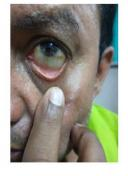

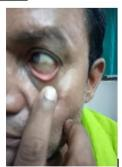

## **CONCLUSION**

Homoeopathic medicine selected on the basis of homoeopathic principles proved to be very effective in this case of subconjunctival haemorrhage and shown remarkable results in the treatment. Arnica was selected on the basis of particulars and keeping in mind the knowledge of Materia Medica and homoeopathic philosophy. Treatment was continued only for 3 days. Medicine was given in very few doses which appeared very effective in treatment of the case.

The potency selection was done on the basis of susceptibility of the patient as stated by Dr Close<sup>5</sup>

 The greater the characteristic symptoms of the drug in the case, the greater the susceptibility to the remedy and the higher the potency required.

- Age: Medium and higher potency for children.
- Higher potencies for sensitive, intelligent persons.
- Higher potencies for person of intellectual or sedentary occupation and those exposed to excitement or to the continual influence of drugs.
- In terminal condition even the crude drugs may be required.

This case of subconjunctival haemorrhage re-established the strength of homoeopathy and proves the homoeopathic principles and philosophy as stated by Dr Hahnemann. It also elicited that homoeopathy can cure such type of emergency case in very few doses in a very short period of time without any aggravation and side effects.

#### **REFERENCES**

- Tarlan, Bercin & Kiratli, Hayyam. (2013). Subconjunctival haemorrhage: Risk factors and potential indicators. Clinical ophthalmology (Auckland, N.Z.).
   7. 1163-1170. 10.2147/OPTH.S35062.
- Kierstan Boyd, what is a subconjunctival Haemorrhage

- [Internet]. American Academy of Ophthalmology; May 16, 2022. [Cited on 10 Aug 2022]. Available from: https://www.aao.org/
- 3. World Health Organisation (WHO), icd10data.com, 2022 ICD-10 -CM Diagnosis code [Internet], Geneva, Switzerland, World Health Organisation 1993. [Cited on 11 Aug 2022].

https://www.icd10data.com/ICD10CM /Codes/H00-H59/H10-H11/H11-/H11.3

- Schroyens F. Radar 10 Homoeopathic Repertory Software. CDROM. Available from: <a href="http://www.archibel.com/radar10.html">http://www.archibel.com/radar10.html</a>. [Last accessed 31 April 2022].
- Close Stuart M. The Genius of Homoeopathy: Lectures and Essays on homoeopathic philosophy. Homoint.org [Internet]. New York. Nanopathy, 1981. [Accessed on 2 April 2022]. <a href="http://www.homeoint.org/books4/close/index.htm">http://www.homeoint.org/books4/close/index.htm</a>.

**How to Cite this Article-** Vishwakarma A., A Case Report On Subconjunctival Haemorrhage. TUJ. Homo & Medi. Sci. 2022;5(4):76-80.

Conflict of Interest: None Source of Support: Nil